

ISSN: 0976-3031

Available Online at <http://www.recentscientific.com>

CODEN: IJRSFP (USA)

International Journal of Recent Scientific Research
Vol. 15, Issue, 01, pp.4503-4511, January, 2024

**International Journal of
Recent Scientific
Research**

DOI: 10.24327/IJRSR

Research Article

COMPARATIVE EVALUATION OF DEPIGMENTATION USING CERAMIC SOFT TISSUE TRIMMING BUR VERSUS SCALPEL FOR TREATMENT OF PHYSIOLOGICAL GINGIVAL MELANIN HYPERPIGMENTATION: A RANDOMIZED CONTROLLED TRIAL

¹Jain Priyanka P, ²Sanadi Rizwan M and ³Pol Kavita G.

Department of Periodontics, Y.M.T. Dental College and Hospital, Kharghar, Navi Mumbai

DOI: <http://dx.doi.org/10.24327/ijrsr.20241501.0845>

ARTICLE INFO

Article History:

Received 18th December, 2023

Received in revised form 28th December, 2023

Accepted 15th January, 2024

Published online 28th January, 2024

Keywords:

hyperpigmentation, scalpel depigmentation technique, ceramic soft tissue trimming bur

ABSTRACT

Aims: The present trial aimed to comparatively evaluate depigmentation using ceramic soft tissue trimming bur versus scalpel for treatment of physiological gingival melanin hyperpigmentation. **Materials and Methods:** Subjects within the age range of 20-45 years of either sex, reporting to the Out Patient Department with chief complaint of blackish appearance of gums (physiological gingival melanin hyper pigmentation) were selected for the study. A total of sixty-two sites with physiological gingival melanin hyper pigmentation were selected by convenience sampling technique. **Statistical analysis used:** The results of the trial were analysed for statistical significance. **Results:** It was observed that this minimally invasive surgical technique with ceramic soft tissue trimming bur resulted in reduction of the gingival melanin hyper pigmentation with minimal bleeding, rapid wound healing and less post-operative pain and discomfort. **Conclusions:** It was concluded that ceramic soft tissue trimming bur was effective in the treatment of gingival melanin hyper pigmentation.

Copyright© The author(s) 2024, This is an open-access article distributed under the terms of the Creative Commons Attribution License, which permits unrestricted use, distribution and reproduction in any medium, provided the original work is properly cited.

INTRODUCTION

A smile expresses a feeling of joy & success and can reflect self-confidence and kindness. Gingival health and appearance are essential components of an attractive smile, and removal of unsightly-pigmented gingiva is a necessity for a pleasant and confident smile.¹

The gingiva color is described as coral pink. It is determined by several factors such as epithelial thickness, degree of keratinization, pigments within the gingival epithelium & the size and number of blood vessels.² Melanin, carotene, reduced haemoglobin, and oxyhemoglobin are the main pigments which contributes to the normal colour of the oral mucosa.³

Gingival pigmentation is the deposition of coloring matter, coloration or discoloration by a pigment pertaining to the gingiva.⁴ Melanin, melanoid, carotene, reduced hemoglobin, soft keratin and oxyhemoglobin were identified as pigments.⁵ Melanin, an aturally occurring brown pigment, contributes to the endogenous pigmentation of skin, gingiva and remainder of the oral mucous membrane.⁶ Gingival melanin pigmentation may be multifactorial, physiological or pathological and it occurs in all human races.⁷ Gingival melanin hyperpigmentation is caused due to excessive melanin deposition by the melanocytes that are primarily located in the basal and supra-basal layers of the epithelium.⁸ Gingival melanin hyper pigmentation is one of the issues which determine the smile of

an individual. Especially when it is associated with a gummy smile, it not only becomes an esthetic concern, but also a psychological concern for an individual.⁹

Melanin hyperpigmentation can be attributed to both endogenous and exogenous factors. Endogenous factors include medical conditions such as Addison's disease, Peutz-Jegher's syndrome, Von Recklinghausen's disease (neurofibromatosis) etc.¹⁰ The exogenous factors are heavy metals such as copper, mercury, silver, bismuth, arsenic, lead, and gold or some kind of tattoos like intentional amalgam or graphite.¹¹ Gingival depigmentation is a periodontal plastic surgical procedure whereby the gingival hyperpigmentation is removed or reduced by various techniques.¹² It can be carried out by various methods such as scalpel surgical technique, bur abrasion method, Electrosurgery, Cryosurgery, Lasers, Radiosurgery, chemical methods and methods aimed at masking the pigmented gingiva. (Free gingival graft, Acellular dermal matrix allograft).¹³ Although various treatment modalities have been reported for depigmentation, the selection of the appropriate technique should be based on clinical experience and the individual operator's preferences. Most of the surgical modalities have disadvantages such as poor wound healing, post-operative pain, not acceptable to the clinicians or the patients, expensive, requires more clinical expertise and difficulty in controlling penetration depth. To overcome this, a

*Corresponding author: **Dr. Jain Priyanka P**

Department of Periodontics, Y.M.T. Dental College and Hospital, Kharghar, Navi Mumbai

new modality such as ceramic soft tissue trimming bur had thus been introduced.

Ceramic soft tissue trimming bur can often replace laser, electro-surgery and surgical blades. It is a flame shaped biocompatible hard oxide zirconia point bur with head size 15mm, head length 8mm and total length 25mm. This minimally invasive surgical technique with ceramic soft tissue trimming bur leads to minimal bleeding, less post-operative pain and discomfort, rapid wound healing. Ceramic soft tissue trimming bur culminates final refinement to the post-operative deepithelialized area.

The literature on the use of Ceramic soft tissue trimming burs in the treatment of gingival hyperpigmentation is very limited. Hence, the present study was conducted to comparatively evaluate gingival depigmentation using ceramic soft tissue trimming bur versus scalpel for treatment of physiological gingival melanin hyperpigmentation.

Aim of the Study

To comparatively evaluate depigmentation using ceramic soft tissue trimming bur versus scalpel for treatment of physiological gingival melanin hyperpigmentation.

Objectives of the Study

1. To evaluate depigmentation using ceramic soft tissue trimming bur for treatment of physiological gingival melanin hyperpigmentation.
2. To evaluate depigmentation using scalpel for treatment of physiological gingival melanin hyperpigmentation.
3. To compare depigmentation using ceramic soft tissue trimming bur and scalpel for treatment of physiological gingival melanin hyperpigmentation.

MATERIALS AND METHODS

Study design was a Parallel arm, Randomized clinical trial. Subjects within the age range of 20-45 years of either sex, reporting to the Out Patient Department of Periodontology of a recognized dental college with chief complaint of blackish appearance of gums (physiological gingival melanin hyperpigmentation) were recruited for the study. A total of sixty-two sites with physiological gingival melanin hyperpigmentation were selected by convenience sampling technique. Approximately 26 sites per group completed the trial at the endpoint follow up, considering the attrition samples which lost on follow-up. Ethical clearance was obtained from the ethical committee of the institute. Subjects were explained about the nature of the study in detail and in a language best understood by them. An informed signed consent was obtained from the subjects who were willing to participate in the study. A detailed case history was recorded. Subjects were randomly grouped as:

1. **Group A** (n=31, ceramic soft tissue trimmer used for depigmentation)
2. **Group B** (n=31, scalpel depigmentation technique)

Subjects of either sex between the age group of 20-45 years were included in the study. Systemically healthy and co-operative subjects with physiological gingival melanin hyperpigmentation (DOPI score 2 and 3) and with esthetic concern were included. Subjects with autoimmune or endocrine disorders were excluded from the study. Smokers, Pregnant and

lactating mothers and subjects taking medications which may cause gingival melanin hyperpigmentation were also excluded.

Assessment of clinical parameters

The gingival melanin pigmentation was assessed by the Dummett-Gupta Oral Pigmentation Index (Dummett CO, Gupta OP, 1964)¹⁹ from left first premolar to the right first premolar. The wound healing was assessed by Healing Index (Landry RG, Turnbull RS, Howley T 1988)²⁰ from left first premolar to the right first premolar region. The intensity of pain or discomfort was assessed by the Visual Analogue Scale (Matthews DC, McCulloch CAG 1993)⁷³ ranging from 0 (no pain) to 10 (severe pain).

METHODOLOGY

All the selected subjects received thorough scaling and root planing and were motivated to maintain good oral hygiene. Modified Bass technique of brushing were explained and demonstrated to them. Photographs were taken for all subjects in the same dental set up with the same position with fixed magnification and distance (at base line, 7th day, 1 month and 6 months).

Surgical protocol

The surgical procedure for Group A (Ceramic soft tissue trimming bur) performed was as follows:

1. Presurgical rinse and perioral scrubbing was performed.
2. Adequate local anaesthesia was obtained using 2% Lignocaine HCl with 1:80000 Adrenaline.
3. Ceramic soft tissue trimming bur was used in the high-speed revolutions per minute without water coolant spray to excise the pigmented layer of gingival epithelium.
4. After removing the entire pigmented epithelium with ceramic soft tissue trimmer, the exposed surface was irrigated with saline and any remnant of pigmented tissue left over was removed.
5. The solution of Evion 400mg capsule was then applied to the post-operative surgical area.
6. Post-surgical instructions were given to all the subjects.
7. Subjects were advised to rinse with 0.2% chlorhexidine gluconate mouthwash twice daily for 15 days.
8. Ibuprofen 400 mg twice daily for three days was prescribed post operatively.
9. Subjects were recalled after 1 week and post-surgical evaluation.
10. Post-surgical assessment of clinical parameters was done at 1 week, 1 month and 6 months.

The surgical procedure for Group B (Scalpel Depigmentation Technique) performed was as follows:

1. Presurgical rinse and perioral scrubbing was performed.
2. Adequate local anaesthesia was obtained using 2% Lignocaine HCl with 1:80000 Adrenaline.
3. A Bard Parker handle with a No.15 blade was used to remove the pigmented layer.
4. The exposed surface was irrigated with saline and any remnant of pigmented tissue left over was removed.

5. The surgical area was then covered with a periodontal dressing.
6. Post-surgical instructions were given to all the subjects.
7. Subjects were advised to rinse with 0.2% chlorhexidine gluconate mouthwash twice daily for 15 days.
8. Ibuprofen 400 mg twice daily for three days was prescribed post operatively.
9. Subjects were recalled after 1 week and post-surgical evaluation.
10. Post-surgical assessment of clinical parameters was done at 1 week, 1 month and 6 months.

RESULTS

Subjects were recalled post-surgery at 7th day, 1 month and 6 months for follow-up. All of them were compliant and there were no dropouts from the study. Healing was uneventful in both the groups (Group A and Group B). The changes in the clinical parameters over 6 months were recorded. The data obtained was tabulated and subjected to statistical analysis.

Group A



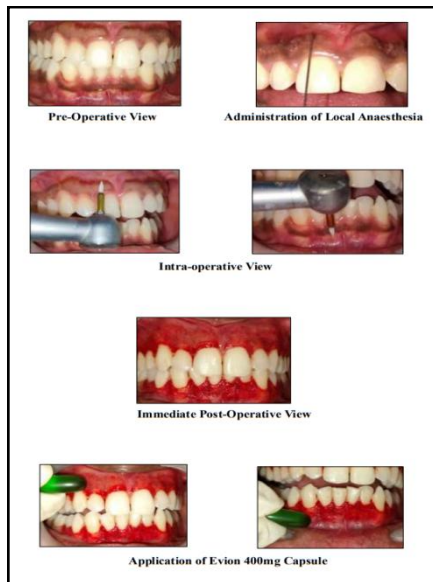

Group A (cont.)



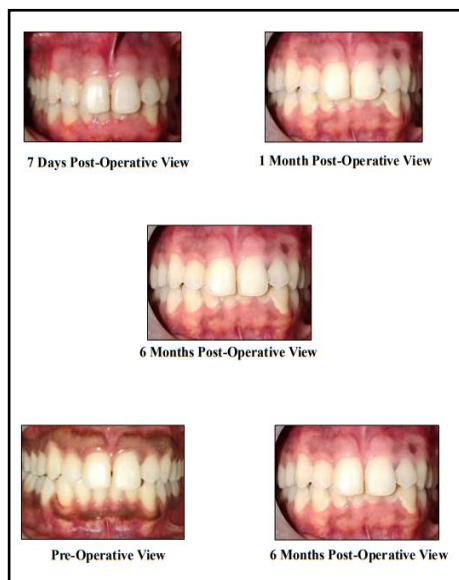

Group B



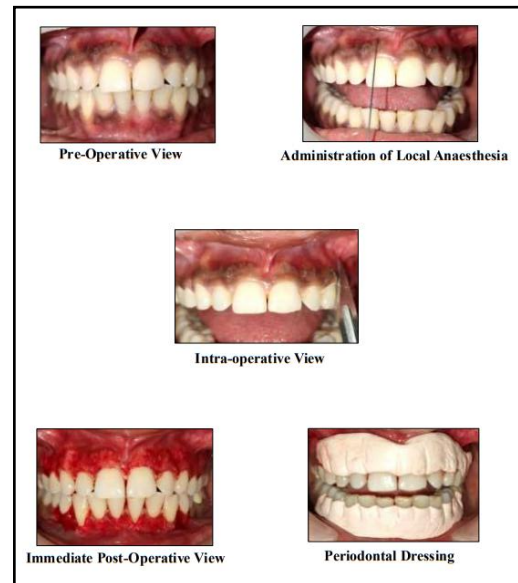

Group B (cont.)



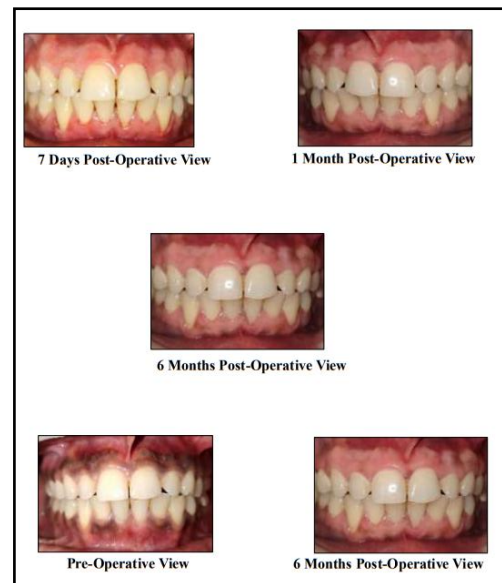

Statistical analysis

All data were entered into a computer by giving coding system, proofed for entry errors. Data obtained was compiled on a MS Office Excel Sheet (v 2019, Microsoft Redmond Campus, Redmond, Washington, United States). Data was subjected to statistical analysis using Statistical package for social sciences (SPSS v 26.0, IBM). Descriptive statistics like frequencies and percentage for categorical data, Mean & SD for numerical data has been depicted.

Normality of numerical data was checked using Shapiro- Wilk test & was found that the data did not follow a normal curve; hence non-parametric tests have been used for comparisons. Inter group comparison (2 groups) was done using Mann Whitney U test. Intra group comparison was done using Friedman's (for >2 observations) followed by pair wise comparison using Wilcoxon Signed rank test. Comparison of frequencies of categories of variables with groups was done using chi square test.

For all the statistical tests, $p < 0.05$ was considered to be statistically significant, keeping α error at 5% and β error at 20%, thus giving a power to the study as 80%.

* = statistically significant difference (p<0.05)
 ** = statistically highly significant difference (p<0.01)
 # = non-significant difference (p>0.05) ... for all tables

Dummet-Gupta Oral Pigmentation Index (Dummett CO, Gupta OP, 1964) ^{23, 24}

The gingival melanin pigmentation was assessed using Dummet-Gupta Oral Pigmentation Index (Dummett CO, Gupta OP, 1964) ^{23, 24} at baseline, 7th day, 1 month and 6 months. On intragroup comparison, there was a statistically highly significant difference seen between the time intervals in both the groups (p<0.01) with higher values at baseline.

The mean DOPI values for Group A were: baseline (2.54 ± 0.508), 7th day (0.00 ± 0.000), 1 months (0.15 ± 0.368) and 6 months (0.15 ± 0.368) respectively. (Table-1, Graph-1) The mean DOPI values for Group B were: baseline (2.23 ± 0.430 mm), 7th day (0.00 ± 0.000), 1 months (0.00 ± 0.000) and 6 months (0.08 ± 0.272) respectively. (Table-1, Graph-1)

On intra group comparison the DOPI in Group A from baseline to 6 months was (2.38 ± 0.637) and in Group B was (2.15 ± 0.368) (Table-2, Graph-2a).

On intergroup comparison over a period of 6 months, the mean DOPI in Group A from baseline to 7th day was (2.57 ± 0.508) in Group A while (2.23 ± 0.430) in Group B. This difference between the groups was statistically significant (p=0.024) (Table-2, Graph-2a). The DOPI in Group A from baseline to 1 month was (2.38 ± 0.637) while (2.23 ± 0.430) in Group B. This difference between the groups was not statistically significant (p=0.213) (Table-2, Graph-2a). The DOPI in Group A from baseline to 6 months was (2.38 ± 0.637) while (2.15 ± 0.368) in Group B. This difference between the groups was not statistically significant (p=0.071) (Table-2, Graph-2a).

The DOPI in Group A from 7th day to 1 month was (0.15 ± 0.368) while (0.00 ± 0.000) in Group B. This difference between the groups was statistically significant (p=0.039) (Table-2, Graph-2b). The DOPI in Group A from 7th day to 6 months was (0.15 ± 0.368) while (0.08 ± 0.272) in Group B. This difference between the groups was not statistically significant (p=0.390) (Table-2, Graph-2b). The DOPI in Group A from 1 month to 6 months was (0.00 ± 0.000) while (0.08 ± 0.272) in Group B. This difference between the groups was not statistically significant (p=0.153) (Table-2, Graph-2b)

Table 1- Intragroup comparison of changes in DOPI Score over a period of 6 months

DOPI Score at Test Group	Baseline	7 th day	1 month	6 months	P value
Mean	2.54	0.00	0.15	0.15	0.000*
SD	0.508	0.000	0.368	0.368	
DOPI Score at Control Group	Baseline	7 th day	1 month	6 months	P value
Mean	2.23	0.00	0.00	0.08	0.000*
SD	0.430	0.000	0.000	0.272	

Graph 1 - Intragroup comparison of changes in DOPI Score over a period of 6 months



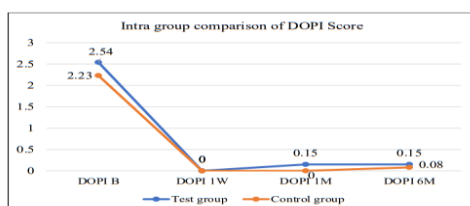

Healing Index (Landry RG, Turnbull RS, Howley T 1988)¹¹

The woundhealing was assessed using Healing Index (Landry RG, Turnbull RS, Howley T 1988) at baseline, 7th day, 1 month and 6 months.

On intragroup comparison there was a statistically highly significant difference seen between the time intervals in both the groups (p<0.01) with higher values at 6 months. The mean woundhealing values for Group A were: 7th day (3.46 ± 0.508), 1 month (5.00 ± 0.000) and 6 months (5.00 ± 0.000) respectively. (Table-3, Graph-3) The mean wound healing values for Group B were 7th day (2.96 ± 0.871), 1 month (4.77 ± 0.430) and 6 months (5.00 ± 0.000) respectively (Table-3, Graph-3). On intragroup comparison the mean woundhealing values for Group A from 7th day to 6 months was (1.54 ± 0.508) and in Group B was (2.04 ± 0.871). (Table-4, Graph-4)

Table 2- Intergroup comparison of changes in DOPI Score over a period of 6 months

DOPI Score	Test Group		Control Group		P value
	Mean	SD	Mean	SD	
B to 1W	2.54	0.508	2.23	0.430	0.024*
B to 1M	2.38	0.637	2.23	0.430	0.213#
B to 6M	2.38	0.637	2.15	0.368	0.071#
1W to 1M	0.15	0.368	0.00	0.000	0.039*
1W to 6M	0.15	0.368	0.08	0.272	0.390#
1M to 6M	0.00	0.000	0.08	0.272	0.153#

Graph 2a- Intergroup comparison of changes in DOPI Score over a period of 6 months



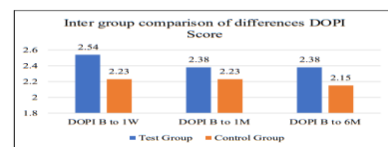

Graph 2b- Intergroup comparison of changes in DOPI Score over a period of 6 months

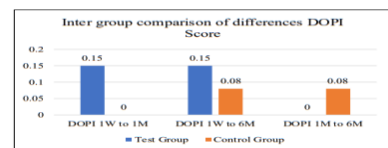

n intergroup comparison over a period of 6 months, the mean woundhealing values from 7th day to 1 month was (1.54 ± 0.508) in Group A while (1.88 ± 0.766) in Group B. This difference between the groups was not statistically significant (p=0.102) (Table-4, Graph-4). The mean woundhealing values from 7th day to 6 months was (1.54 ± 0.508) in Group A while (2.04 ± 0.871) in Group B. This difference between the groups was statistically significant (p=0.016) (Table-4, Graph-4). The mean woundhealing values from 1 month to 6 months was (0.00 ± 0.000) in Group A while (0.23 ± 0.430) in Group B. This difference between the groups was statistically significant. (p=0.010). (Table-4, Graph-4)

Table 3 - Intragroup comparison of changes in Healing Index Score over a period of 6 months

Healing Index Score at Test Group	7 th day	1 month	6 months	P value
Mean	3.46	5.00	5.00	0.000*
SD	0.508	0.000	0.000	
Healing Index Score at Control Group	7 th day	1 month	6 months	P value
Mean	2.96	4.77	5.00	0.000*
SD	0.871	0.430	0.000	

Graph 3 - Intragroup comparison of changes in Healing Index Score over a period of 6 months



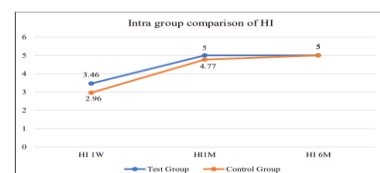

Visual Analogue Scale (Matthews DC, McCulloch CAG 1993)⁷³

The intensity of pain or discomfort was assessed using Visual Analogue Scale (Matthews DC, McCulloch CAG 1993) at baseline, 7th day, 1 month and 6 months.

On intragroup comparison there was a statistically highly significant difference seen between the time intervals in both the groups ($p < 0.01$) with higher values at baseline. The mean intensity of pain or discomfort for Group A were: baseline (0.15 ± 0.368), 7th day (0.00 ± 0.000), 1 month (0.00 ± 0.000) and 6 months (0.00 ± 0.000) respectively. (Table-5, Graph-3) The mean intensity of pain or discomfort for Group B were: baseline (5.46 ± 1.303), 7th day (1.69 ± 1.087), 1 month (0.27 ± 0.452) and 6 months (0.00 ± 0.000) respectively (Table-5, Graph-5). On intragroup comparison mean intensity of pain or discomfort in Group A from baseline to 6 months was (0.04 ± 0.196) and in Group B was (1.69 ± 1.087) (Table-6, Graph-6a)

Table 4- Intergroup comparison of changes in Healing Index Score over a period of 6 months

Healing Index Score	Test Group		Control Group		P value
	Mean	SD	Mean	SD	
1W to 1M	1.54	0.508	1.88	0.766	0.102#
1W to 6M	1.54	0.508	2.04	0.871	0.016*
1M to 6M	0.00	0.000	0.23	0.430	0.010*

Graph 4- Intergroup comparison of changes in Healing Index Score over a period of 6 months



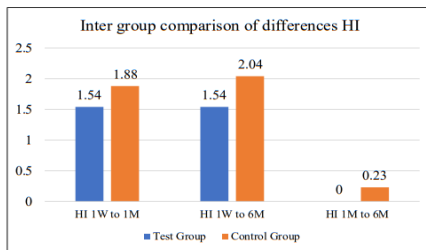

On intergroup comparison over a period of 6 months, the mean intensity of pain or discomfort from baseline to 7th day was (0.04 ± 0.196) in Group A while (1.65 ± 0.977) in Group B. This difference between the groups was statistically significant ($p=0.000$) (Table-6, Graph-6a). The mean intensity of pain or discomfort from baseline to 1 month was (0.04 ± 0.196) in Group A while (1.65 ± 0.977) in Group B. This difference between the groups was statistically significant ($p=0.000$) (Table-6, Graph-6a). The mean intensity of pain or discomfort from baseline to 6 months was (0.04 ± 0.196) in Group A while (1.69 ± 1.087) in Group B. This difference between the groups was statistically significant ($p=0.000$) (Table-6, Graph-6a). The mean intensity of pain or discomfort from 7th day to 1 month was (0.00 ± 0.000) in Group A while (0.00 ± 0.000) in Group B. This difference between the groups was not statistically significant ($p=1.000$) (Table-6, Graph-6b). The mean intensity of pain or discomfort from 7th day to 6 months was (0.00 ± 0.000) in Group A while (0.27 ± 0.452) in Group B. This difference between the groups was highly statistically significant ($p=0.005$) (Table-6, Graph-6b). The mean intensity of pain or discomfort from 1 month to 6 months was (0.00 ± 0.000) in Group A while (0.27 ± 0.452) in Group B. This difference between the groups was highly statistically significant ($p=0.005$) (Table-6, Graph-6b).

Table 5- Intragroup comparison of changes in VAS Score over a period of 6 months

VAS Score at Test Group	Baseline	7 th day	1 month	6 months	P value
Mean	0.15	0.00	0.00	0.00	0.000*
SD	0.368	0.000	0.000	0.000	
VAS Score at Control Group	Baseline	7 th day	1 month	6 months	P value
Mean	5.46	1.69	0.27	0.00	0.000*
SD	1.303	1.087	0.452	0.000	

Graph 5 - Intragroup comparison of changes in VAS Score over a period of 6 months

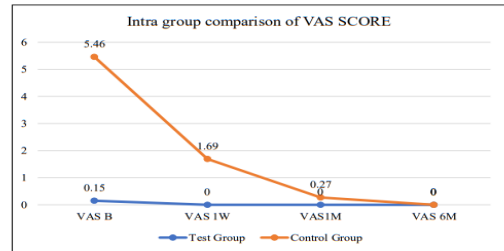

Table 6- Intergroup comparison of changes in VAS Score over a period of 6 months

VAS Score	Test Group		Control Group		P value
	Mean	SD	Mean	SD	
B to 1W	0.04	0.196	1.65	0.977	0.000**
B to 1M	0.04	0.196	1.65	0.977	0.000**
B to 6M	0.04	0.196	1.69	1.087	0.000**
1W to 1M	0.00	0.000	0.00	0.000	1.000#
1W to 6M	0.00	0.000	0.27	0.452	0.005**
1M to 6M	0.00	0.000	0.27	0.452	0.005**

Graph 6a- Intergroup comparison of changes in VAS Score over a period of 6 months



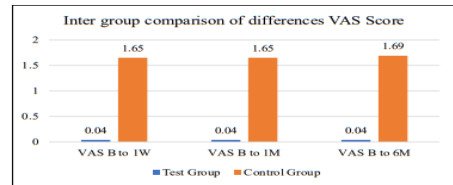

Graph 6b- Intergroup comparison of changes in VAS Score over a period of 6 months



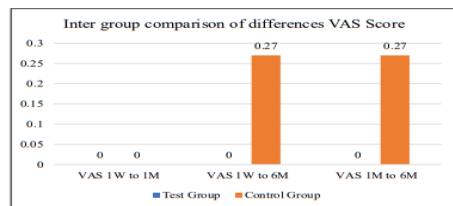

DISCUSSION

Gingival health and its appearance are pivotal components of a good smile. Gingival melanin hyperpigmentation is an aesthetic concern amongst many individuals with a high lip line and a gummy smile. Although, this does not pose a medical problem, demands for cosmetic correction of gingival melanin hyperpigmentation have become increasingly common in today's aesthetically driven world of dentistry.^{74, 75}

Melanin pigmentation appear in the gingiva as early as 3 hours after birth.⁷⁶ Physiologic pigmentation is probably genetically determined, but Dummet CO (1971)⁷⁶ suggested the degree of pigmentation is related to mechanical, physical and chemical stimulation. Melanin hyperpigmentation may be associated with conditions like endocrine disturbances, Albright's syndrome, malignant melanoma, Peutz-Jegher's syndrome, Addison's disease and Von Recklinghausen's disease.

Gingival depigmentation is a periodontal plastic surgical procedure aimed at removing or reducing the hyperpigmentation. Since gingival depigmentation is a cosmetic procedure, the technique should be simple, less technique sensitive and minimally invasive.⁷⁷ Various depigmentation techniques include chemical exfoliation of the pigmented tissue, bur abrasion, scalpel surgery, cryosurgery, electrosurgery, gingival grafts, and laser.⁷⁸ Most of these techniques involve removal of the full thickness of the epithelium and part of the papillary connective tissue layer. These techniques may result in harmful effects such as chemical burn, delayed healing, excessive pain and discomfort, bone necrosis and difficulty to control the depth of penetration.⁷⁰

The selection of a particular technique for depigmentation should be based on experience of clinician, affordability of patient's and preferences. Hence, there is a need for a minimally invasive surgical gingival depigmentation technique. Therefore, the present study was conducted to comparatively evaluate depigmentation using ceramic soft tissue trimming bur versus scalpel for treatment of physiological gingival melanin hyperpigmentation.

In this study, sixty-two sites with physiological gingival melanin hyperpigmentation, having a DOPI score of 2 or 3 (Dummett CO and Gupta OP 1964)^{23, 24} were selected. Twenty-six selected sites underwent depigmentation using Ceramic soft tissue trimming bur, whereas the remaining twenty-six sites underwent depigmentation using scalpel surgical technique. The surgical procedure was performed under aseptic precautions and subjects were recalled at 7th day, 1 month and 6 months postoperatively for follow up examination and assessment of clinical parameters.

Scalpel depigmentation technique, which was first illustrated by Dummett and Bolden (1963)⁷⁹. Surgical bur abrasion method was first reported by Ginwalla et al (1966)⁸⁰ which involves de-epithelisation of pigmented areas of the gingiva by using high speed rotary instruments.

Ceramic soft tissue trimming bur is a rotating bur. It is a rotating scalpel for soft tissue which promotes coagulation with minimal bleeding. Ceramic soft tissue trimming bur point is made from a very hard and durable bio-compatible oxide material. They are made up of mixed ceramic composed of Zircon-dioxide partly stabilized by Yttrium and Aluminium ceramic. They are used at 300,000 rpm - 450,000 rpm without cooling. Here, the kinetic energy is converted to heat. It secures a nice and gentle cut.

The gingival melanin pigmentation index (DOPI) score was assessed using Dummett-Gupta Oral Pigmentation Index (Dummett CO, Gupta OP, 1964)^{23,24} at baseline, 7th day, 1 month and 6 months. In the present study, on intragroup comparison there was a statistically highly significant difference seen for DOPI score at baseline as compared to 7th day, 1 month and 6 months ($p < 0.01$) follow up. However, on intergroup comparison there was a statistically highly significant difference seen at baseline and 1 month in the Group A ($p < 0.01$). Test sites treated with ceramic soft tissue trimming bur showed slight or no pigmentation as compared to control sites treated with scalpel depigmentation technique over a period of 6 months. The findings of this study were similar to those reported by Goldar K et al (2020)⁴² and Negi R et al

(2019)⁴¹. Goldar K et al (2020)⁴² stated that ceramic soft tissue trimmer showed delayed re-pigmentation index than rest all other procedures. Negi R et al (2019)⁴¹ stated that DOPI scores were significantly reduced from baseline in sites treated with ceramic soft tissue trimmer bur and LASER.

The wound healing was assessed using Healing Index (Landry RG, Turnbull RS, Howley T 1988)¹¹ at baseline, 7th day, 1 month and 6 months. In the present study, on intragroup comparison there was a statistically highly significant difference seen for wound healing index score at baseline as compared to 7th day, 1 month and 6 months ($p < 0.01$) follow up. However, on intergroup comparison there was a statistically highly significant difference seen at 1 week and 1 month in the Group A ($p < 0.01$). In this study, sites treated with ceramic soft tissue trimming bur resulted in rapid wound healing as compared to scalpel depigmentation technique over a period of 6 months. The finding of this study was similar to those reported by Goldar K et al (2020)⁴² and Negi R et al (2019)⁴¹. Goldar K et al (2020)⁴² stated that ceramic soft tissue trimmer has a better healing index compared to other procedures. Negi R et al (2019)⁴¹ showed ceramic soft tissue trimmer bur treated areas healed faster compared to LASER treated areas.

The intensity of pain or discomfort was assessed using Visual Analogue Scale (Matthews DC, McCulloch CAG 1993)⁷³ at baseline, 7th day, 1 month and 6 months. In the present study, on intragroup comparison there was a statistically highly significant difference seen for VAS score at baseline as compared to 7th day, 1 month and 6 months ($p < 0.01$) follow up. However, on intergroup comparison there was a statistically highly significant difference seen at baseline, 1 week and 1 month in the Group B ($p < 0.01$). In this study, sites treated with ceramic soft tissue trimming bur resulted in minimal or no pain as compared to scalpel depigmentation technique over a period of 6 months. The finding of this study was similar to the study conducted by Goldar K et al (2020)⁴². Goldar K et al (2020)⁴² showed ceramic soft tissue trimmer has a low pain index compared to other procedures. However, Negi R et al (2019)⁴¹ stated that ceramic soft tissue trimming bur treated patients reported slight to moderate pain as compared to LASER.

The reappearance of melanin pigment after a period of clinical depigmentation is called as repigmentation. Repigmentation may be related to the technique used in depigmentation procedure and the race of the patient. The mechanism of repigmentation is explained by migration theory, according to this theory active melanocytes from the adjacent pigmented tissues migrate to treated areas, causing re-pigmentation. Repigmentation may also be attributed to the melanocytes which are left during surgery as stated by Ginwalla et al (1966).⁸⁰ These may become activated and start synthesizing melanin.

In this study, out of 26 sites treated with ceramic soft tissue trimming bur, 22 sites resulted in delayed repigmentation at 6 months as compared to scalpel depigmentation technique where 24 sites resulted in delayed repigmentation at 1 month and 6 months.

The pattern of recurrence with re-pigmentation was patchy in distribution and due to its mild intensity, the results were considered to be satisfying for the patients. Recurrence can be prevented by the entire removal of melanin including free gingiva and interdental papilla since repigmentation starts as a result of migrating melanocytes from free gingiva. Adequate

tissue removal may not be possible at the marginal gingiva and interdental papilla region due to close proximity of the adjacent teeth. Ginwalla et al⁸⁰ reported re-pigmentation in 50% of their cases between 24 and 55 days.

Kawar NI et al (2021)⁸¹ in a case report presented a simple non-invasive gingival sculpting depigmentation technique, using a combination of diamond burs and scalpels. They stated that gingival sculpting is minimally invasive procedure that which renders excellent esthetic results.

The findings of this study were similar to a systematic review and meta-analysis conducted by Gul M et al (2019)⁷², where they assessed the most effective method for the management of physiologic gingival hyperpigmentation. They concluded that, surgical stripping has been the conventional treatment of choice, but the new techniques are equally effective or even better than conventional scalpel surgery when different parameters were assessed.

In this study, ceramic soft tissue trimming bur treated areas required minimal chair side time and effort with delayed repigmentation than scalpel depigmentation technique. The finding of this study was not in accordance with the study reported by Abdelmagyd HA et al (2019).⁸² They stated that gingival depigmentation using scalpel method has an advantage of being effective and requires minimum time and effort with the lowest rate of repigmentation compared to laser and abrasion methods.

Thus, within the limitations of the present study, this minimally invasive surgical technique with ceramic soft tissue trimming bur resulted in reduction of the gingival melanin hyperpigmentation with minimal bleeding, rapid wound healing and less post-operative pain and discomfort. Hence, the use of ceramic soft tissue trimming bur might prove to be a boon in achieving aesthetic satisfaction. Occurrence of repigmentation needs to be assessed and comparative evaluation of repigmentation, evidence of repigmentation with ceramic soft tissue trimming bur versus scalpel depigmentation technique needs to be done are the limitations of the study.

CONCLUSION

The present study was conducted to comparatively evaluate depigmentation using ceramic soft tissue trimming bur versus scalpel for treatment of physiological gingival melanin hyperpigmentation.

A total of 52 sites with physiological gingival melanin hyperpigmentation and with esthetic concerns for the same were included in this study. 26 sites with gingival melanin hyperpigmentation were treated using ceramic soft tissue trimming bur in the Group A, whereas scalpel depigmentation technique was performed in the other 26 sites in the Group B. The clinical parameters were assessed at baseline, 7th day, 1 month and 6 months.

There was a statistically significant decrease in the pigmentation scores, wound healing index scores as well as the degree of pain and discomfort at 6 months as compared to the baseline scores.

Thus, within the limits of this study, it can be concluded that the effectiveness of ceramic soft tissue trimming bur in the treatment of gingival melanin hyperpigmentation is clinically favourable. This minimally invasive surgical technique with Ceramic soft tissue trimming bur is better than scalpel depigmentation technique as it causes minimal bleeding, rapid

wound healing and less post-operative pain and discomfort as compared to scalpel depigmentation technique. Hence, the use of ceramic soft tissue trimming bur might prove to be a boon in achieving aesthetic satisfaction.

References

1. Doshi Y, Khandge N, Byakod G, Patil P. Management of gingival pigmentation with diode laser: Is it a predictive tool? *Int J Laser Dent* 2012; 2(1): 29-32.
2. Fiorellini JP, Kim DM, Uzel NG. Clinical features of gingivitis. In: Newman MG, Takei HH, Klokkevold PR, Carranza FA, (ed.). *Carranza's Clinical Periodontology*. St. Louis: Elsevier; 2012.p.112-113.
3. Dummett CO. Oral pigmentation: First symposium on oral pigmentation. *J Periodontol* 1960; 31: 356-360.
4. Almas K, Sadig W. Surgical treatment of melanin-pigmented gingiva; an esthetic approach. *Indian J Dent Res* 2002; 13(2): 70-73.
5. Dummett CO, Barends G. Pigmentation of the oral tissues: a review of the literature. *J Periodontol* 1967; 38(5): 369-378.
6. Ibusuki M. The color of gingiva studied by visual color matching Part II. Kind, location and personal difference in color of the gingiva. *Bull Tokyo Med Dent Univ* 1975; 22: 281-292.
7. Prasad D, Sunil S, Mishra R, Sheshadri. Treatment of gingival pigmentation: A case series. *Indian J Dent Res* 2005; 16: 171-176.
8. Murthy MB, Kaur J, Das R. Treatment of gingival hyperpigmentation with rotary abrasive, scalpel, and laser techniques: A case series. *J Indian Soc Periodontol* 2012; 16(4): 614-619.
9. Sanadi RM, Pillai MV, Chawla V. Gingival melanin depigmentation using cryotherapy: a case report. *Global J Res Analysis* 2019; 8(1): 459-461.
10. Cheraskin E. Diagnosis of pigmentations of the oral tissues. In: Dumette CO, consulting editor. *First Symposium on Oral pigmentation*. *J Periodontol* 1960; 31: 375-382.
11. Rawal YS, Burrell R, Hamidi SC, Kalmar JR, Tatakis DN. Diffuse pigmentation of maxillary attached gingiva: Four cases of the cultural practice of gingival tattoo. *J Periodontol* 2007; 78: 170-173.
12. Malhotra S, Sharma N, Basavaraj P. Gingival esthetics by depigmentation. *J Periodontal Med Clin Pract* 2014; 1: 79-84.
13. Lin YH, Tu YK, Lu CT, Chung WC, Huang CF, Huang MS, Lu HK. Systematic Review of Treatment Modalities for Gingival Depigmentation: A Random Effects Poisson Regression Analysis. *J Esthetic Res Dent* 2014; 26(3): 162-178.
14. Cicek Y, Ertas U. The normal and pathological pigmentation of oral mucous membrane: a review. *J Contemp Dent Pract*. 2003; 15; 4(3):76-86.
15. Moneim RA, El Deeb M, Rabea AA. Gingival pigmentation (cause, treatment and histological preview). *Futur Dent J* 2017 1; 3(1): 1-7.
16. Dummett CO, Barends G. Oromucosal pigmentation: an updated literary review. *J Periodontol*. 1971; 42(11): 726-736.
17. Bayindir F, Bayindir YZ, Gozalo-Diaz DJ, Wee AG. Coverage error of gingival shade guide systems in measuring color of attached anterior gingiva. *J Prosthet Dent* 2009; 101(1): 46-53.

18. Özbayrak S, Dumlu A, Ercalik-Yalcinkaya S. Treatment of melanin-pigmented gingiva and oral mucosa by CO2 laser. *Oral Surg Oral Med Oral Pathol Oral Radiol Endod* 2000; 90: 14-15.
19. Dummett CO. Oral tissue color changes (I). *Quintessence Int.* 1979; 10(11): 39-45.
20. Brown FH, Houston GD. Smoker's melanosis- A case report. *J Periodontol.* 1991; 62(8): 524-527.
21. Gorsky M, Buchner A, Fundoianu-Dayana D, Aviv I. Physiologic pigmentation of the gingiva in Israeli Jews of different ethnic origin. *Oral Surg Oral Med Oral Pathol* 1984; 58(4): 506-509.
22. Patsakas A, Demetriou N, Angelopoulos A. Melanin pigmentation and inflammation in human gingiva. *J Periodontol* 1981; 52 (11): 701-704.
23. Dummett CO, Gupta OP. Estimating the epidemiology of oral pigmentation. *J National Med Assoc* 1964; 56(5): 419-420.
24. Raman RA, Pratebha B, Jananni M, Saravanakumar R. Computerized Intensity Values to Objectivize Dummett-Gupta Classification of Physiologic Gingival Pigmentation. *Clin Adv Periodontics* 2015; 5(2): 140-145.
25. Hedin CA. Smoker's melanosis. Occurrence and localization in the attached gingiva. *Arch Dermatol* 1977; 113: 1533 -1538.
26. Hanioka T, Tanaka K, Ojima M, Yuuki K. Association of melanin pigmentation in the gingiva of children with parents who smoke. *Pediatrics* 2005; 116(2): 186-190.
27. Kumar S, Bhat SG, Bhat MK. Development in techniques for gingival depigmentation-An update. *Indian J Dent* 2012; 3: 213-221.
28. Peeran SW, Ramalingam K, Peeran SA, Altaher OB, Alsaid FM, Mugrabi MH. Gingival pigmentation index proposal of a new index with a brief review of current indices. *European J Dent* 2014; 8(2): 287-290.
29. Dummett CO. Oral tissue color changes. *Ala J Med Sci* 1979; 16: 274-283.
30. Roshna T, Nandakumar K. Anterior esthetic gingival depigmentation and crown lengthening: Report of a case. *J Contemp Dent Pract.* 2005; 6(3): 139-147.
31. Almas K, Sadiq W. Surgical approach of melanin pigmented gingival; An esthetic approach. *Indian J Dent Res* 2002; 13(2): 70-73.
32. Farnoosh AA. Treatment of gingival pigmentation and discoloration for esthetic purposes. *Int J Periodontics Rest Dent* 1990; 10: 312-319.
33. Thangavelu A, Elavarasu S, Jayapalan P. Pink esthetics in periodontics – Gingival depigmentation: A case series. *J Pharm Bioall Sci.* 2012; 4: 186-190.
34. Atsawasuwan P, Greethong K, Nimmanon V. Treatment of gingival hyperpigmentation for esthetic purposes by Nd: YAG laser: Report of 4 cases. *J Periodontol.* 2000; 71: 315-321.
35. Yeh CJ. Cryosurgical treatment of melanin pigmented gingiva. *Oral Surg Oral Med Oral Pathol Oral Radiol Endod* 1998, 86: 660-663.
36. Tamizi M, Taheri M. Treatment of severe physiologic gingival pigmentation with free gingival autograft. *Quintessence Int.* 1996; 27(8): 555-558.
37. Fowler EB, Breault LG, Galvin BG. Enhancing physiologic pigmentation utilizing a free gingival graft. *Pract Periodontics Aesthet Dent* 2000; 12: 193-196.
38. Hirschfeld I, Hirschfeld L. Oral pigmentation and method of removing it. *Oral Surg Oral Med Oral Pathol* 1951; 4: 1012-1016.
39. Pontes AE, Pontes CC, Souza SL, Novaes AB Jr, Grisi MF, Taba M Jr. Evaluation of the efficacy of the acellular dermal matrix allograft with partial thickness flap in the elimination of gingival melanin pigmentation - A comparative clinical study with 12 months of follow-up. *J Esthet Restor Dent* 2006, 18: 135-143.
40. Phillips GE, John V. Use of a subepithelial connective tissue graft to treat the area pigmented with graphite. *J Periodontol.* 2005; 76: 1572-1575.
41. Negi R, Gupta R, Dahiya P, Kumar M, Bansal V, Samlok JK. Ceramic soft tissue trimming bur: A new tool for gingival depigmentation. *J Oral Biol Craniofac Res* 2019; 9(1): 14-18.
42. Goldar K, Chaubey KK, Agarwal S, Agarwal T. Gingival depigmentation by gingival ceramic trimmer. *Univ J Dent Sci* 2020; 6(1): 43-48.
43. Lagdive S, Doshi Y, Marawar PP. Management of Gingival Hyperpigmentation Using Surgical Blade and Diode Laser Therapy: A Comparative Study. *J Oral Laser Appl* 2009; 9(1): 41-47.
44. Anoop S, Abraham S, Ambili R, Mathew N. Comparative evaluation of gingival depigmentation using scalpel and diode laser with 1 year follow-up. *Int J Laser Dent* 2012; 2(3): 87-91.
45. Grover HS, Dadlani H, Bhardwaj A, Yadav A, Lal S. Evaluation of patient response and recurrence of pigmentation following gingival depigmentation using laser and scalpel technique: A clinical study. *J Indian Soc Periodontol* 2014; 18(5): 586-592.
46. Butchibabu K, Koppolu P, Tupili MK, Hussain W, Bolla VL, Patakota KR. Comparative evaluation of gingival depigmentation using a surgical blade and a diode laser. *J. Dent. Lasers.* 2014; 8(1): 20-25.
47. Bhardwaj A, Uppoor AS, Naik DG. A comparative evaluation of management of melanin pigmented gingiva using a scalpel and laser. *J Interdisciplinary Dentistry.* 2014; 4(3): 135-139.
48. Sanadi R, Suthar N, Bhusari BM, Chelani L. Gingival depigmentation using Scalpel technique versus laser technique: A case report. *J Dent Med Sci* 2015; 14(8): 38-40.
49. Maniyar M, Kukreja E, Gaikwad R. Comparative Evaluation of two treatment modalities for a patient with Pigmented Gingiva. *J Indian Dent. Assoc.* 2015; 9(6): 35-40.
50. Nagati RR, Ragul M, Al Qahtani NA, KS R. Clinical effectiveness of gingival depigmentation using conventional surgical scrapping and diode laser technique: a quasi experimental study. *Glob J Health Sci* 2017; 9(3): 296-303.
51. Suragimath G, Lohana MH, Varma S. A split mouth randomized clinical comparative study to evaluate the efficacy of gingival depigmentation procedure using conventional scalpel technique or diode laser. *J Lasers Med Sci* 2016; 7(4): 227-232.

52. Sagar G, Rajesh N, Kumar T, Reddy K K, Shankar B S, Sandeep V. Comparative evaluation of two surgical techniques using conventional scalpel method and diode laser for treatment outcome of depigmentation: 6 months follow-up study. *J Dent Lasers* 2016; 10: 2-9.
53. Prasad D, Sunil S, Mishra R. Treatment of gingival pigmentation: A case series. *Indian J Dent Res* 2005; 16(4): 171-176.
54. Mani A, Mani S, Shah S, Thorat V. Management of gingival hyperpigmentation using surgical blade, diamond bur and diode laser therapy- A case report. *J Oral Laser Appl* 2009; 9(4): 227-232.
55. Kathariya R, Pradeep AR. Split mouth de-epithelization techniques for gingival depigmentation: A case series and review of literature. *J Indian Soc Periodontol* 2011; 15(2): 161-168.
56. Gokhale ST, Vatsala V, Gupta R, Gupta I. Treatment of gingival hyperpigmentation by scalpel surgery and electrosurgery: a split mouth design. *Indian J Dent Sci* 2011; 3(4): 10-11.
57. Bhusari BM, Kasat S. Comparison between scalpel technique and electrosurgery for depigmentation: A case series. *J Indian Soc Periodontol* 2011; 15(4): 402-405.
58. Murthy MB, Kaur J, Das R. Treatment of gingival hyperpigmentation with rotary abrasive, scalpel and laser techniques: A case series. *J Indian Soc Periodontol* 2012; 16(4): 614-619.
59. Thangavelu A, Elavarasu S, Jayapalan P. Pink esthetics in periodontics–Gingival depigmentation: A case series. *J Pharm Bioallied Sci* 2012; 4(Suppl 2): S186-S190.
60. Pasupuleti K, Reddy R, Roopa D, Sahitya S, Swamy N. Aesthetic gingival depigmentation procedures: clinical and patient responses. *J Stomat Occ Med* 2012; 5: 28–37.
61. Kikani A, Parikh H, Sheth T, Nayak K. Aesthetic management of gingival hyperpigmentation by electrocautery with review of literature - A Case Report. *J Ahmedabad Dent Coll Hosp* 2011; 2(2): 99-104.
62. Mahesh HV, Harish MR, Shashikumar BM, Ramya KS. Gingival pigmentation reduction: A novel therapeutic modality. *J Cutan Aesthet Surg*, 2012; 5(2): 137-140.
63. Deepa D, Chawla A, Srivastava P. Gingival Depigmentation By Scalpel, Diode Laser And Electrosurgery-A Case Report. *Indian J Dent Sci* 2013; 5(1): 62-64.
64. Kaushik N, Srivastava N, Kaushik M, Gaurav V. Efficacy of different techniques of gingival depigmentation; A comparative evaluation with a case report. *Int J Laser Dent* 2013; 3(2): 68-72.
65. Gupta G, Kumar A, Khatri M, Puri K, Jain D, Bansal M. Comparison of two different depigmentation techniques for treatment of hyperpigmented gingiva. *J Indian Soc Periodontol* 2014; 18(6): 705-709.
66. Varghese AI, Byju M, Abraham SS, Isac S, Anto A. Case Report Revel the pink-gingival depigmentation: report of two cases. *Sch J Dent Sci*, 2015; 2(2B): 159-162.
67. Sheel V, Purwar P, Dixit J, Rai P. Ancillary role of vitamin C in pink aesthetics. *British Med J Case Rep* 2015; 65: 27-31.
68. Narayanekar SD, Deshpande NC, Dave DH, Thakkar DJ. Comparative evaluation of gingival depigmentation by tetrafluoroethane cryosurgery and surgical scalpel technique. A randomized clinical study. *Contemp. Clin. Dent.* 2017; 8(1): 90-95.
69. Renganath MJ, Ramakrishnan T, Vidya Sekhar MN, Ebenezer M, Anithadevi S. Black to pink: A case report of treating gingival hyperpigmentation. *Int J Cur Res Rev* 2017; 9: 14-17.
70. Yussif NM, Rahman AR, ElBarbary A. Minimally invasive non-surgical locally injected vitamin C versus the conventional surgical depigmentation in treatment of gingival hyperpigmentation of the anterior esthetic zone: A prospective comparative study. *Clin Nutr Exp*; 24: 54-65.
71. Wagle SV, Agrawal AA, Sankhe R. Gingival depigmentation using scalpel. *Biomed Biotechnol Res J* 2018; 2(3): 223-225.
72. Gul M, Hameed MH, Nazeer MR, Ghafoor R, Khan FR. Most effective method for the management of physiologic gingival hyperpigmentation: A systematic review and meta-analysis. *J Indian Soc Periodontol.* 2019; 23(3): 203-215.
73. Matthews DC, McCulloch CA. Evaluating patient perceptions as short-term outcomes of periodontal treatment: A comparison of surgical and non-surgical therapy. *J Periodontol.* 1993 Oct; 64(10): 990-997.
74. Prasad S, Agrawal N, Reddy N. Gingival depigmentation: A case report. *People's J Sci Res* 2010; 3(1): 27-29.
75. Javali M, Tapashetti R, Deshmukh J. Esthetic management of gingival hyperpigmentation: Report of two cases. *Int J Dent Clin* 2011; 3(2): 115-116.
76. Dummett CO. Physiologic pigmentation of the oral and cutaneous tissues in the negro. *J Dent Res* 1946; 25: 421-32.
77. Lin YH, Tu YK, Lu CT, Chung WC, Huang CF, Huang MF, Lu HK. Systematic Review of Treatment Modalities for Gingival Depigmentation: A Random-Effects Poisson Regression Analysis. *J Esthet Restor Den* 2014; 26: 162–78.
78. Doshi Y, Khandge N, Byakod G, Patil P. Management of gingival pigmentation with diode laser. Is it a predictive tool? *Int J Laser Dent* 2012; 2 (1): 29-32.
79. Suchetha A, Shahna N, Bhat D, Mand AS, Sapna N. A review on gingival depigmentation procedures and repigmentation. *Int J Applied Dent Sci* 2018; 4: 336-41.
80. Ginwalla TM, Gomes BC, Varma BR. Surgical removal of gingival pigmentation. (A preliminary study). *J Indian Dent Assoc* 1966; 38(6): 147-50.
81. Kawar NI, Alrayyes SM, Khuzam M, Haddad JR, Tilwani SK. Gingival Sculpting: A Simple Gingival Depigmentation Technique Using Bur Abrasion and Scalpel Combined—A Case Report. *Clin adv periodontics* 2021; 11(3): 145-149.
82. Abdelmagyd HA, Al-Ahmari MM, Shetty SR. Treatment of gingival hyperpigmentation using different techniques. *J Datta Meghe Inst Med Sci Univ* 2019; 14(1): 50-55.

How to cite this article: Jain Priyanka P, Sanadi Rizwan M and Pol Kavita G. (2023). Comparative evaluation of depigmentation using ceramic soft tissue trimming bur versus scalpel for treatment of physiological gingival melanin hyperpigmentation: a randomized controlled trial. *Int J Recent Sci Res.* 15(01), pp.4503-4511.