

Available Online at http://www.recentscientific.com

CODEN: IJRSFP (USA)

International Journal of Recent Scientific Research Vol. 9, Issue, 9(E), pp. 29000-29008, September, 2018 International Journal of Recent Scientific Re*r*earch

DOI: 10.24327/IJRSR

Research Article

PRE-OPERATIVE EVALUATION OF FISTULA IN ANO BY MR-FISTULOGRAPHY

Manohar Banasode., Joishupendra Kumar., Shettychetan Vithal., Deepak Ravanikar and Fahid Rahman CH

Department of Radiodiagnosis, JJMMC Davangere

DOI: http://dx.doi.org/10.24327/ijrsr.2018.0909.2777

ARTICLE INFO

ABSTRACT

Article History: Received 15th June, 2018 Received in revised form 7th July, 2018 Accepted 13th August, 2018 Published online 28th September, 2018

Key Words:		
СТ	Computed Tomography	
EAS	External Anal Sphincter	
EAUS	EndoanalUltrasound	
FLASH	Spoiled Fast Low-angle Shot	
IAS	Internal Anal Sphincter	
MRI	Magnetic Resonance Imaging	
SD (Sd)	Standard Deviation	
STIR	Short Tau Inversion Recovery	
T1 WI	T1 weighted imaging	
TSE	Turbospinecho	

MRI has become the method of choice for evaluating perianal fistulae due to its ability to display the anatomy of the sphincter muscles orthogonally, with good contrast resolution. In this study we give an outline of classification of perianal fistulae and present a pictoral assay of sphincter anatomy and the MRI findings in perianal fistulae. In the present study on evaluation of the MRI findings we found that - In 40 cases 32 patients had single tract (80%), 8 cases had multiple tracts (20%). 38 cases (95%) had single external opening, rest of 2 cases (5%) multiple external opening 26 cases (65%) had single internal opening, 14 cases had multiple internal opening. 7 (17.8%) cases shows ramification. 26 cases (65%) intersphincteric fistulae seen. 12 cases (30%) transphincteric fistulae seen. 2 cases (5%) extrasphincteric fistulae seen. In present study 8 cases were presented with swelling. The mean age on present study was 34 (Sd+) 2.3 years. The youngest case was 21 years and elder was 61 years. The most cases were in 26-45 years.

Copyright © **Manohar Banasode** *et al*, **2018**, this is an open-access article distributed under the terms of the Creative Commons Attribution License, which permits unrestricted use, distribution and reproduction in any medium, provided the original work is properly cited.

INTRODUCTION

Perianal fistulization is an uncommon but important condition of the gastrointestinal tract that causes substantial morbidity. Perianal fistulae occur in approximately 10 of 100000 persons with two fold to fourfold male predominance.

A fistulae-in-ano an abnormal hallow tract or cavity that is lined with granulation tissue and that connects a primary opening inside the anal canal to a secondary opening in perianal skin. Its common surgical problem with which patient present to clinician.

Although anal fistulae were known to Hippocrates and have been described throughout the centuries, they began to receive special attention in the 19th century.

Goodsall, who described the coarse of fistulous tracts from the skin to the anus and Park's, whose classification of fistulae in relation to anal anatomy is widely used in surgical practice.¹

As such, the vast majority of these infections are acute and significant majority is a contributory to chronic, low-grade infections.²

Infection and anal gland drainage obstruction may lead to an acute perianal abscess. Some abscesses may resolve spontaneously via internal drainage into the anal canal, whereas others may require surgical incision and drainage 3-5 Abscesses that are inadequately or incompletely drained will persist and may ultimately seek additional drainage pathways through the intersphincteric space or across the sphincter complex and, in the process, create fistulous tracts.³⁻⁵

Most of these anal fistulae are easy to diagnose with a good source of light, a proctoscope and digital rectal examination. Despite this establishing a complete cure of these anal fistulae is very problematic for these two reasons. First cause being the affection of the disease with respect to the site. Secondly, the significant percentage of these diseases persists orresumes when the correct type of surgery is not adopted or when

^{*}Corresponding author: Manohar Banasode

Department of Radiodiagnosis, JJMMC Davangere

postoperative care is insufficient, or intra-operative if the extensions are lost or unnoticed.^{2,3}

Also anal fistula needs to differentiated from the following processes, which do not communicate with the anal canal like the hidradenitissuppurativa, infected inclusion cysts, pilonidal disease, bartholin gland abscess in females.⁵⁻⁷

The state of the spectrum requires the importance of finding the most common cause and therefore⁹⁻¹¹ a better understanding of the targeted and specialized management of the condition. In today's scenario where time is money and litigation is a recalling rule. Better handling of a fistula would be through the images to see the possible pathways and the branching followed by definitive surgery.

MR Fistula is the best imaging mode when it comes to soft tissue, especially the perianal region because it can help identify the presence of abscesses and extensions that would otherwise be lost during surgery and thus prevent recurrences.¹²⁻¹⁵

In view of the above said we did a study "Pre-Operative Evaluation of Fistula In Ano By Magnetic Resonance Fistulography" with the aim to correlate the MRI findings with clinical examination and classify them.

METHODOLOGY

Source of data

This prospective study had been carried out with main source of data for the study were patients from following teaching hospitals attached to Bapuji Education Association J.J.M. Medical College, Davangere.

- 1. Bapuji Hospital
- 2. Chigateri General Hospital, Davangere.

Method of collection of data

Study period: 2 years.

Sample size: Proposed to evaluate 40 cases.

The study period was 2 years (August 2016 to August 2018). This study evaluated 40 patients with clinical diagnosis of perianal fistulae.

Inclusion criteria

- All clinically suspected cases of fistulae-in-ano.
- Patients of all age groups.

Exclusion criteria

- Contraindication for MR including incompatible implants.
- Patients with claustrophobia.

MRI Technique

• Imaging system Philips Achieva 1.5 Tesla will be used for imaging.

Protocol

- Coil surface coil
- T1 & T2 WI in multiple planes with and without fat saturation
- STIR

- Contrast enhanced imaging will be performed, only if indicated.
- Obtained data analysed and tabulated.
- All patients underwent surgery as a primary treatment modality and intraoperative details of the fistula were recorded.
- MRI findings were compared with intraoperative records, which were considered as gold standard in treatment.
- Different sequences and their combination were analyzed for best determination of the fistula.

Objectives of the study

- To determine the type of fistula
- To delineate extent of fistulae with ramification and abscess
- To identify the internal opening

Interpretation and Conclusion

MRI imaging of perianal fistulae relies on the inherent high soft tissue contrast resolution and the multiplanar display of anatomy by this modality.

MRI is especially useful in patients with fistulae associated with Crohn's disease and those with recurrent fistulae as there entities are associated with branching fistulous tracts mixed extrusions are the commonest cause of recurrence.

T2W images (TSE & fat saturated) provide good contrast between the hyperintense fluid in the tract and the hypointense fibrous wall of the fistulae while providing good delineation of the layer of anal sphincters. In our experience axial T2W fat suppressed images were the most useful for locating fistulous tracts.

Gadolinium enhanced T1W images are useful to differentiate a fluid filled tract from an area of inflammation. The tract wall enhances where as control portion is hypointense.

The exact location of the primary tract is most easily visualized on axial images. The presence of disruption of the external anal sphincter differentiates a transphincteric fistula from an intersphincteric one. The internal opening of the fistula is also best seen in this plane.

Coronal images depicts the levator plane, thereby allowing differentiation of supralevator from infralevator infection. A combination of an axial and longitudinal series (coronal, sagittal) will provide all the necessary details.

RESULTS

Total 40 patients evaluated in this study. The presence/absence of external sphincter involvement and the location of the internal opening.

- Out of 40 fistulae 26 (65%) were intersphincteric, 12 (30%) were transphincteric, two (5%) was extrasphincteric, No suprasphincteric fistula was encountered in the study.
- 25 fistulae (71%) were simple where as 11 (29%) showed complications like abscess formation, branching course, and inflammatory tissue.

Intersphincteric Fistulous Tract MRI

Table 1 Intersphincteric fistulous tract MRI

Intersphincteric fistulous tract MRI	Frequency	Percentage
Yes	26	65%
No	14	35%
Total	40	100%

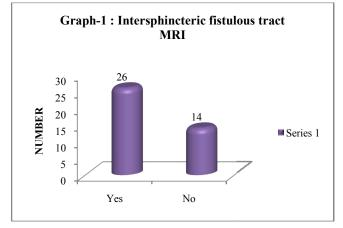

In the present study on evaluation of the MRI findings we found that in 26 casesIntersphincteric fistulous was seen.

Transphincteric Tract MRI

 Table 2 Transphincteric tract

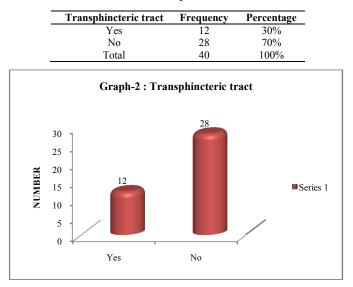

In the present study on evaluation of the MRI findings we found Transphincteric tract in 12 cases, 30%

Extasphincteric tract

 Table 3 Extasphincterictract

Suprasphincterictract	Frequency	Percentage
Yes	2	5%
No	38	95%
Total	40	100%

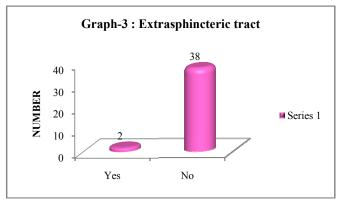

Internal Opening MRI

 Table 5 Internal opening

Internal opening	Frequency	Percentage
1'O clock	2	5%
11'O clock	5	12.5%
12'O clock	17	42.5%
2'O clock	2	5%
2,3'O clock	1	2.5%
2,5,6'O clock	1	2.5%
6,10,11'O clock	1	2.5%
6'O clock	11	27.5%
Total	40	100%

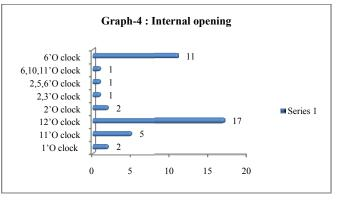

In the present study on evaluation of the MRI findings the above table and graph show the level of internal openings.

External Opening MRI

 Table 6 External opening

External opening	Frequency	Percentage
Single	38	95%
Multiple	2	5%
Total	40	100%

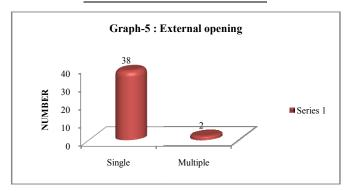

In the present study on evaluation of the MRI findings we found that in 38 cases a single opening was seen. In 2 cases

multiple openings (two openings) were seen representation was seen, on the same side.

Comparison of gender distribution

Present study 40 patients (32 males and 8 female).

Comparison of age

Present study 26-45 years 34 (Sd+) 2.3 years.

Type of fistula:

26 cases (65%)	-	Intersphincteric
12 cases (30%)	-	Transphincteric
2 cases (5%)	-	extrasphincteric

ST. James's university hospital classification type -MRI

In the present study on evaluation of the MRI findings we found that in 19 cases a single opening Belonged to Type I and 13 Cases to Type III St. James's university hospital classification type

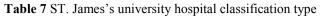

St. Jame's University	Frequency	Percentage
Ι	19	47.5%
II	3	7.5%
III	13	32.5%
IV	4	10%
V	1	2.5%
Total	40	100

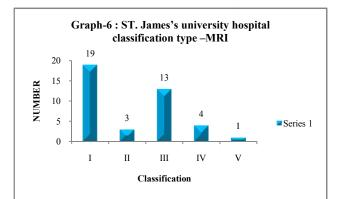

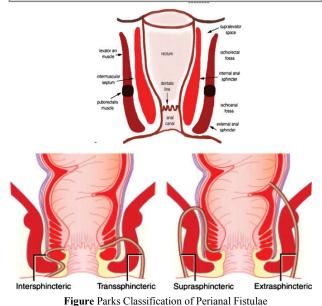

Demographic DATA

Table 8 Age distribution

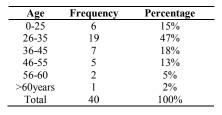

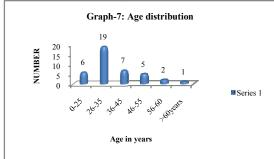

The mean age on the present study was 34(SD+) 2.3 years. The youngest case was 21 years and an elder was 61 years of age most cases were in the age group 26-45 years. *Gender*

Table 9 Gender distribution



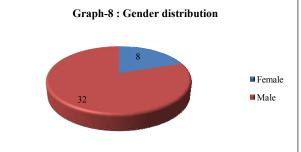

In the present study we found that 32 cases 92% were males as compared to 8 cases 8% females were affected with fistula. In the present study all 40 cases were presented with discharge.

Discharge

Table 10 Discahrge

Discharge	Frequency	Percentage
Yes	40	100%
No	-	-
Total	40	100%

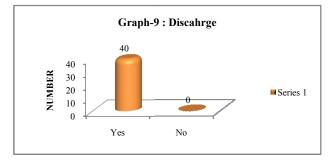

Horse shoe shaped ramification MRI

Table 11 Horse shoe shaped ramification MRI

Horse shoe shaped ramification	Frequency	Percentage
No	33	82.2%
Yes	7	17.8%
Total	40	100%

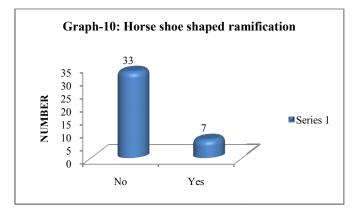

In the present study on evaluation of the MRI findings we found that in 7 cases Horse shoe shaped ramification was seen.

Case Illustration Photographs

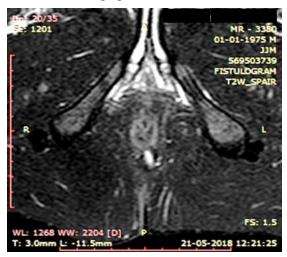

Axial T2 WI showingintersphincteric fistula

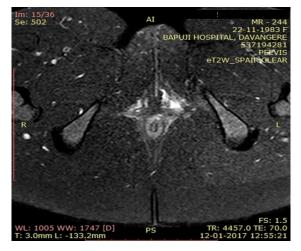

AxialT2 spair showing extrasphincteric tract

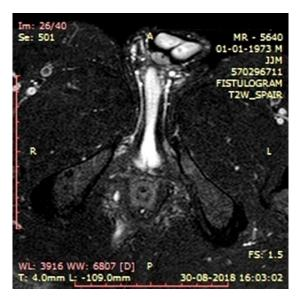

AxialT2 spair showing blind ending sinus

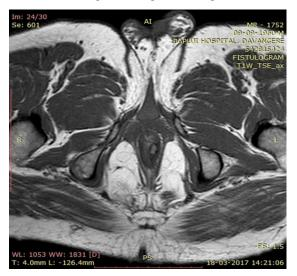

Axial T2WI showing internal opening

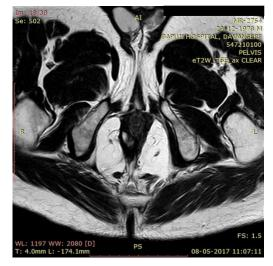

Axial T2WI showing transphincteric fistula with horse shoe ramification

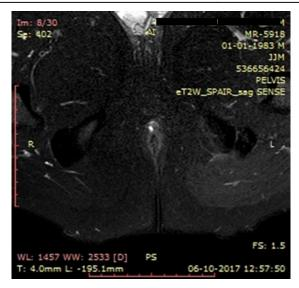

Axial T2 spair image showing intersphincteric fistula

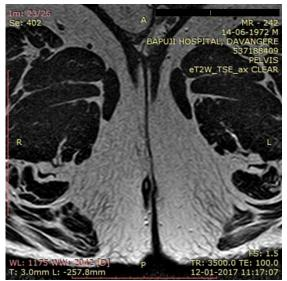

Axial T2 WI showing external opening

DISCUSSION

As multiple medical and surgical treatment options exist, imaging plays a critical role in accurately characterizing perianal fistulas to individualize management strategy. Differences in the classification scheme have been shown to have an impact on prediction of prognosis. Imaging options include fistulography, computed tomography (CT), anal endosonography, and MRI.

MRI classification of perianal fistulae has been significantly associated with clinical outcome, with MRI grades differing significantly between satisfactory and unsatisfactory outcomes. MRI evaluation of perianal fistula has also revealed additional diagnostic information in the preoperative setting, especially for complicated disease

MRI evaluation and classification of perianal fistulae can be standardized with a high degree of diagnostic accuracy therefore reducing interobserver variability.

Comparison of Gender Distribution

In our study we found that 92 % were males as compared to 8 % females were affected with fistula.

Rishi Philip Mathew⁶², 28 (93%) were males and 2 (7%) were females.

 Table 12 Comparison of gender distribution

Study	Gender distribution
Marina Garcés-Albir, et al	14 patients (11 men and 3 women)
Sthela Maria Murad-Regadaset al	Seventy-four (49%) patients (M: 41, F: 33
Present study	40 patients (32 men and 8 women)

Comparison of Age Distribution

The mean age on our study was 43(sd+) 2.3 years. The youngest case was 24 years and eldest was 82 years of age .most cases were in the age group 26-45 years.

Table 13 Comparison of age distribution

Study	Age distribution	
DariuszWaniczeket	mean age of 47 years (range	
al ⁵⁶	21-77),	
Present study	26-45 years, 34(sd+) 2.3 years	

Type of Fistula

In our study intersphincteric fistulas (24 cases , 60 %)were the most common variety as opposed to the study by Marina Garcés-Albir, *et al*⁵⁵low trans-sphincteric fistulas were the most frequent type found (33, 47.1%) followed by hightranssphincteric (24, 34.3%) and intersphincteric fistulas (13, 18.6%).

Marina Garcés-Albir, *et al*⁵⁵in their study showed that the intraoperative findings were consistent with radiological descriptions of 13 MRI fistulographies. Only in one case, according to surgery findings, it was a transsphincteric fistula with an abscess in the ischioanal fossa, with an orifice in the posterior crypt; the radiologist described it as a transsphincteric, internal blind fistula.

Maier *et al.*⁴⁸ showed a statistically higher efficiency in the detection of perianal fistulas andabscesses in 39 patients with the use of magnetic resonance (84% sensitivity) as compared to endosonography (60% sensitivity). False-positive results were present in 6 patients (15%) examined with MR and in 10 (26%) examined with endosonography

Beets-Tan *et al.*⁴⁹ assessed the usefulness of the method by comparing the results of MRI in patients before surgery with intraoperative findings. They proved that its sensitivity and specificity for fistulous canal detection amounted to 100% and 86%, respectively. For a horseshoe fistula this was 100% and 100%, and for internal openings - 96% and 90%.

MR imaging findings were correlated with the intraoperative surgical finding IN a study by Jajoo*et al.*⁵⁷ MR imaging shows 7 fistulous patients with side branching and 16 with abscess cavity which was 100% intraoperatively correlated. Fifty-six patients out of 60 completely correlated with MRI for primary track which was clinically significant. MRI had 96% sensitivity and 100% specificity for primary tract and internal opening an7 100% sensitivity and specificity for abscess and multiple tracks.

Regina G. H. Beets-Tan *et al.*⁶⁸ The sensitivity and specificity for detecting fistula tracks were 100% and 86%, respectively; abscesses, 96% and 97%, respectively; horseshoe fistulas, 100% and 100%, respectively; and internal openings, 96% and 90%, respectively. Rishi Philip Mathew⁶² MRI had a sensitivity and specificity of 96.15% and 75% respectively. JA Spencer *et al.*⁶⁷ in their study found MR imaging had a sensitivity of 97%, a specificity of 67%, a positive predictive value of 88%, and a negative predictive value of 89%.

DISCUSSION

In the present study on evaluation of the MRI findings we found that

- In 40 cases 32 patients had single tract (80%), 8 cases had multiple tracts (20%).
- 38 cases 95% had single external opening, rest of 2 cases (5%) multiple external opening.
- 26 cases (65%) had single internal opening, 14 cases had multiple internal opening.
- 33 (82.2%) cases shows ramification.
- 26 cases (65%) intersphincteric fistulae seen.
- 12 cases (30%) transphincteric fistulae seen.
- 2 cases (5%) extrasphincteric fistulae seen
- In present study 8 cases were presented with swelling.
- The mean age on present study was 34 (Sd+) 2.3 years. The youngest case was 21 years and elder was 61 years. The most cases were in 26-45 years.

CONCLUSION

Perianal fistulae is a clinical entity with significant patient morbidity. While multiple surgical options exist, recurrence rates and the risk of fecal incontinence are important considerations in management strategy. MRI provides information about the fistulae with great anatomic detail with respect to secondary tracks and abscesses as well as the surrounding pelvic organs. The use of MRI for the identification and classification of perianal fistulae can provide essential information that has been shown to have both preoperative and prognostic value. Preoperative precise localization of the fistulous tract with its internal and external orifice is the main purpose of the diagnostics in perianal fistulas and, to a large extent, determines the effectiveness of surgery.

Bibliography

- 1. Barleben A, Mills S. Anorectal anatomy and physiology. SurgClin North Am 2010; 90:1-15 2.
- Szurowska E, Wypych J, Izycka-Swieszewska E. Perianal fistulas in Crohn's disease: MRI diagnosis and surgical planning. Abdom Imaging 2007; 32:705-718.
- 3. Parks AG. Pathogenesis and treatment of fistulain-ano. BMJ 1961; 1:463-469
- 4. Sainio P. Fistula-in-ano in a defined population: incidence and epidemiological aspects. Ann Chir Gynaecol 1984; 73:219-224.
- 5. Thorson AG, Beaty JS. "Diverticular disease". The ASCRS Textbook of Colon and Rectal Surgery. Springer New York, 2011. 375-393.
- Corman ML. Anal Fistula. Colon & Rectal Surgery. 5thed. Philadelphia, Pa: Lippincott Williams & Wilkins; 2005. Chapter 11.
- Belliveau P. Anal fistula. Current Therapy in Colon and Rectal Surgery. Philadelphia: BC Decker; 1990. 22-7.

- Cosman BC. All's Well That Ends Well: Shakespeare's treatment of anal fistula. Dis Colon Rectum. 1998 Jul. 41(7):914-24.
- Phillips J, Lees N, Arnall F. Current management of fistula-in-ano. Br J Hosp Med (Lond). 2015 Mar. 76 (3):142, 144-7.
- Vasilevsky CA, Gordon PH. Benign Anorectal: Abscess and Fistula. Wolff BG, Fleshman JW, Beck DE, Pemberton JH, Wexner SD, eds. The ASCRS Textbook of Colon and Rectal Surgery. New York, NY: Springer; 2007. Chapter 13.
- 11. Williams JG, Farrands PA, Williams AB, *et al.* The treatment of anal fistula: ACPGBI position statement. Colorectal Dis. 2007 Oct. 9 Suppl 4:18-50.
- 12. Waniczek D, Adamczyk T, Arendt J, Kluczewska E, Kozińska-Marek E. Usefulness assessment of preoperative MRI fistulography in patients with perianal fistulas. *Polish journal of radiology*. 2011 Oct;76(4):40.
- 13. George U, Sahota A, Rathore S. MRI in evaluation of perianal fistula. *Journal of medical imaging and radiation oncology*. 2011 Aug 1;55(4):391-400.
- 14. Khera PS, Badawi HA, Afifi AH. MRI in perianal fistulae. *The Indian journal of radiology & imaging*. 2010 Feb;20(1):53.
- 15. Shorthouse AJ. Anal fistula. *Journal of the Royal Society of Medicine*. 1994 Aug;87(8):491.
- McCourtney JS, Finlay IG. Setons in the surgical management of fistula in ano. *British journal of surgery*. 1995 Apr 1;82(4):448-52.
- Pearn J. Master John of Arderne (1307-1380): a founder of modern surgery. ANZ *journal of surgery*. 2012 Jan 1;82(1□2):46-51.
- 18. Maksimović J, Maksimović M. From history of proctology. Archive of Oncology. 2013;21(1):28-33.
- 19. Graney MJ, Graney CM. Colorectal surgery from antiquity to the modern era. Diseases of the Colon & Rectum. 1980 Sep 1;23(6):432-41.
- 20. Sainio P. Fistula in ano in a defined population. Incidence and epidemiologic aspects. Ann ChirGynaecol. 1984;73:219-24.
- 21. Nelson RL. Anorectal Abscess fistulas. What do we know? SurgClin North Am. 2002;82:1139-51.
- 22. Lunniss PJ, Jenkins PJ, Besser GM, *et al.* Gender differences in incidence of idiopathic fistula-in-ano are not explained by circulating sex hormones. Int J Colorectal Dis. 1995;10(1):25-28.
- 23. Serkova NJ, Brown MS. Quantitative analysis in magnetic resonance spectroscopy: from metabolic profiling to in vivo biomarkers. Bioanalysis. 2012 Feb;4(3):321-41.
- 24. Mitchell DW, DeLong SE. Initial relative ion abundances and relaxation times from apodized, segmented FT/ICR time domain signals. International journal of mass spectrometry and ion processes. 1990 Feb 20;96(1):1-6.
- 25. Ziech M, Felt-Bersma R, Stoker J. Imaging of perianal fistulas. Clinical gastroenterology and hepatology. 2009 Oct 31;7(10):1037-45.
- Low VH. Defecography and Related Radiologic Imaging Techniques. InColonic Diseases 2003 (pp. 345-356). Humana Press.

- 27. Sahni VA, Ahmad R, Burling D. Which method is best for imaging of perianal fistula?. Abdominal imaging. 2008 Jan 1;33(1):26-30.
- Hussain SM, Stoker J, Laméris JS. Anal sphincter complex: endoanal MR imaging of normal anatomy. Radiology. 1995 Dec;197(3):671-7.
- Gage KL, Deshmukh S, Macura KJ, Kamel IR, Zaheer A. MRI of perianal fistulas: bridging the radiologicalsurgical divide. Abdominal imaging. 2013 Oct 1;38(5):1033-42.
- 30. Kashyap P, Bates N. Magnetic resonance imaging anatomy of the anal canal. Journal of Medical Imaging and Radiation Oncology. 2004 Dec 1;48(4):443-9.
- 31. Schäfer A, Enck P, Fürst G, Kahn TH, Frieling T, Lübke HJ. Anatomy of the anal sphincters. Diseases of the colon & rectum. 1994 Aug 1;37(8):777-81.
- Bollard RC, Gardiner A, Lindow S, Phillips K, Duthie GS. Normal female anal sphincter. Diseases of the colon & rectum. 2002 Feb 1;45(2):171-5.
- Hussain SM, Stoker J, Laméris JS. Anal sphincter complex: endoanal MR imaging of normal anatomy. Radiology. 1995 Dec;197(3):671-7.
- DobbenAC, Felt-Bersma RJ, ten Kate FJ, Stoker J. Cross-sectional imaging of the anal sphincter in fecal incontinence. American Journal of Roentgenology. 2008 Mar;190(3):671-82.
- Hussain SM, Stoker J, Laméris JS. Anal sphincter complex: endoanal MR imaging of normal anatomy. Radiology. 1995 Dec;197(3):671-7.
- Stoker J. The anatomy of the pelvic floor and sphincters. In: Bartram CI, DeLancy JOL, Halligan S, Kelvin FM, Stoker J, eds. Imaging pelvic floor disorders. Berlin, Germany: Springer-Verlag, 2003:1 -26.
- 37. Cazemier M, Terra MP, Stoker J, de Lange-de Klerk ES, Boeckxstaens GE, Mulder CJ, Felt-Bersma RJ. Atrophy and defects detection of the external anal sphincter: comparison between three-dimensional anal endosonography and endoanal magnetic resonance imaging. Diseases of the colon & rectum. 2006 Jan 1;49(1):20-7.
- 38. Rociu E, Stoker J, Zwamborn AW, Lameris JS. Endoanal MRI of the anal sphincter in fecal incontinence. RadioGraphics 1999; 19:S171-S177.
- 39. de Miguel Criado J, del Salto LG, Rivas PF, del Hoyo LF, Velasco LG, de lasVacas MI, Marco Sanz AG, Paradela MM, Moreno EF. MR imaging evaluation of perianal fistulas: spectrum of imaging features. Radiographics. 2011 Dec 30;32(1):175-94.
- 40. Halligan S, Stoker J. Imaging of fistula in ano. Radiology. 2006 Apr;239(1):18-33.
- 41. O'Malley RB, Al-Hawary MM, Kaza RK, Wasnik AP, Liu PS, Hussain HK. Rectal imaging: part 2, perianal fistula evaluation on pelvic MRI? What the radiologist needs to know. *American Journal of Roentgenology*. 2012 Jul;199(1):W43-53.
- 42. Gage KL, Deshmukh S, Macura KJ, Kamel IR, Zaheer A. MRI of perianal fistulas: bridging the radiologicalsurgical divide. Abdominal imaging. 2013 Oct 1;38(5):1033-42.

- Buda A M. General candidates of fistula in ano: the role of foreign bodies as causative factors fistulas. Am J Surg. 1941;54:384-387.
- 44. Buie S L., Sr Practice Proctology. 2nd ed. Springfield, IL: Charles C Thomas; 1960.
- Abcarian H. Anorectal infection: Abscess Fistula. Clinics in colon and rectal surgery. 2011 Mar;24(01):014-21.
- Janicke DM, Pundt MR. Anorectal disorders. Emergency medicine clinics of North America. 1996 Nov 1;14(4):757-88.
- 47. Ky A, Sohn N, Weinstein MA, Korelitz BI. Carcinoma arising in anorectal fistulas of Crohn's disease. Diseases of the colon & rectum. 1998 Aug 31;41(8):992-6.
- 48. Shukla HS, Gupta SC, Singh G, Singh PA. Tubercular fistula in ano. British journal of surgery. 1988 Jan 1;75(1):38-9.
- Weisman RI, Orsay CP, Pearl RK, Abcarian H. The role of fistulography in fistula-in-ano. Diseases of the colon & rectum. 1991 Feb 1;34(2):181-4.
- Deen KI, Williams JG, Hutchinson R, Keighley MR, Kumar D. Fistulas in ano: endoanalultrasonographic assessment assists decision making for surgery. Gut. 1994 Mar 1;35(3):391-4.
- 51. Sun MR, Smith MP, Kane RA. Current techniques in imaging of fistula in ano: three-dimensional endoanal ultrasound and magnetic resonance imaging. InSeminars in Ultrasound, CT and MRI 2008 Dec 31; 29(No. 6): 454-471). WB Saunders.
- 52. Lunnis PJ, Armstrong P, Barker PG, Reznek RH, Philips RK. MR imaging of the anal fistulae. Lancet. 1992;340:394-6.
- Khera PS, Badawi HA, Afifi AH. MRI in perianal fistulae. The Indian journal of radiology & imaging. 2010 Feb;20(1):53.
- 54. Waniczek D, Adamczyk T, Arendt J, Kluczewska E, Kozińska-Marek E. Usefulness assessment of preoperative MRI fistulography in patients with perianal fistulas. Polish journal of radiology. 2011 Oct;76(4):40.
- 55. Buchanan GN, Halligan S, Bartram CI, Williams AB, Tarroni D, Cohen CR. Clinical examination, endosonography, and MR imaging in preoperative assessment of fistula in ano: comparison with outcomebased reference standard. Radiology. 2004 Dec;233(3):674-81.
- Maier AG, Funovics MA, Kreuzer SH, Herbst F, Wunderlich M, Teleky BK, *et al.* Evaluation of perianal sepsis: Comparison of anal sonography and MRI. J MagnReson Imaging. 2001;14:254-60.
- 57. Beets-Tan RG, Beets GL, van der Hoop AG, Kessels AG, Vliegen RF, Baeten CG, van Engelshoven JM. Preoperative MR imaging of anal fistulas: does it really help the surgeon?. Radiology. 2001 Jan;218(1):75-84.
- 58. Mullen R, Deveraj S, Suttie SA, Matthews AG, Yalamarthi S. MR imaging of fistula in ano: indications and contribution to surgical assessment. Acta Chirurgica Belgica. 2011 Jan 1;111(6):393-7.
- 59. George U, Sahota A, Rathore S. MRI in evaluation of perianal fistula. *Journal of medical imaging and radiation oncology*. 2011 Aug 1;55(4):391-400.

- 60. Yildirim N, Gökalp G, Öztürk E, Zorluoglu A, Yilmazlar T, Ercan İ, Savci G. Ideal combination of MRI sequences for perianal fistula classification and the evaluation of additional findings for readers with varying levels of experience. Diagnostic and Interventional Radiology. 2012 Jan 1;18(1):11.
- 61. Torkzad MR, Karlbom U. MRI for assessment of anal fistula. Insights into imaging. 2010 May 1;1(2):62-71.
- 62. Rishi Philip Mathew et al.
- 63. D. Schettini et al.
- 64. Ryan B.O.
- 65. NaglaaDaabis
- 66. R.Ba Z.
- 67. JA Spencer *et al*.
- 68. Regina G. H. Beets-Tan et al.
- 69. Parks AG, Gordon PH, Hardcastle JD. A classification of fistula-in-ano. Br J Surg, 1976; 63(1):1-12.
- Schaefer O, Lohrmann C, Langer M. Assessment of anal fistulas with high-resolution subtraction MRfistulography: comparison with surgical findings. J MagnReson Imaging 2004;19(1):91-8.

- Spencer JA, Chapple K, Wilson D, Ward J, Windsor AC, Ambrose NS. Out come after surgery for perianal fistula- predictive value of MR imaging Am J Roetgenol 1998 Aug; 171(2):403-6.
- 72. Jaime de Miguel Criado, *et al.* MR imaging evaluation of perianal fistula; spectrum of imaging features. Radio-Graphic 2012 Jan;32(1):175-194.
- 73. DariuszWaniczek, Tomasz Admaczyk, EwaKozinska, Marek. Usefulness assessment of preoperative MR fistulography in patients with perianal fistula. *Pol J Radiol* 2011 Oct-Dec;76(4):40-44.
- 74. Imaad-urRehaman, SminaAkhtar, AtifRana, UzairLatif, Hassan Saleem. MRI in pre-operative evaluation of peri anal fistula. *J Postgrad Med Inst* 2014;28(3):264-9.
- 75. NalanYildirium, Gokalp G, ErsionOzturk. Ideal combination of MRI sequences for perianal fistula classification and additional findings for readers with varying levels of experience. Diagnostic and Interventional Radiology 2012 Jan-Feb;18(1):11-9.
- 76. Rania E, Mohamed, Dina M, Abo-sheisha. Role of magnetic resonance imaging in pre-operative assessment of ano rectal fistula. *The Egyptian Journal of Radiology* and Nuclear Medicine 2014March ;45(1);35-47

How to cite this article:

Manohar Banasode *et al.*2018, Pre-Operative Evaluation of Fistula in Ano By Mr-Fistulography. *Int J Recent Sci Res.* 9(9), pp. 29000-29008. DOI: http://dx.doi.org/10.24327/ijrsr.2018.0909.2777
